

RECOLOCACIÓN LIO TÓRICO

Dr. Arnaldo Espaillat Matos
Instituto Espaillat Cabral
República Dominicana

Curso 20-304
ASCRS 2015

Declaración de Intereses

ALCON CONSULTANT

Have received lectures fees and travel expenses reimbursement



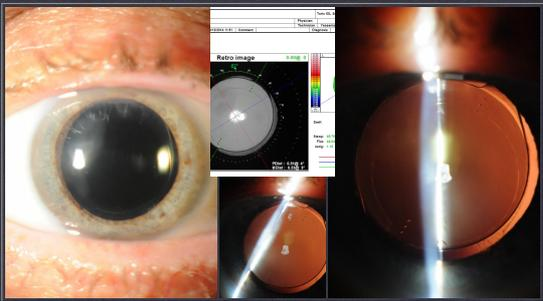

LEUCOMA CORNEAL POST HERPETICO

OPERADO CON FEMTOSEGUNDO Y LIO TORICO

AVSC: 20/150 +1.00 -3.50 X 60° = 20/25 (+2)